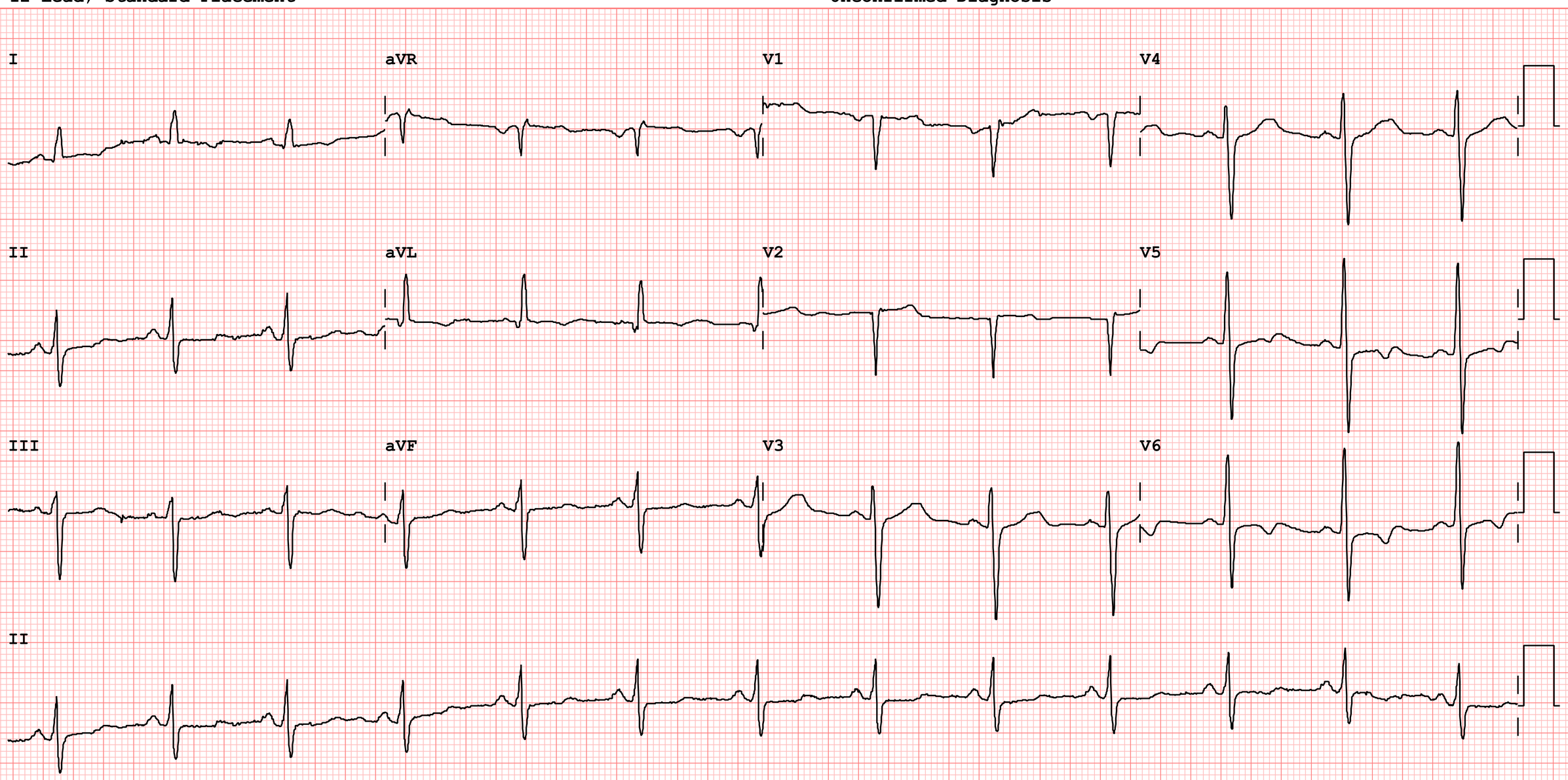
KOTHA UPENDARREDDY 18/08/2022 10:20:56

69 Years Male SRINIVASA HEART CENTRE,HNK,WGL.

Rate	78	. SINUS RHYTHM.....normal P axis, V-rate 50- 99
RR	769	. PROBABLE LEFT ATRIAL ENLARGEMENT.....P >50mS, <-0.10mV V1
PR	136	. LEFT AXIS DEVIATION.....QRS axis (-30,-90)
QRSD	97	. ANTEROSEPTAL INFARCT, OLD.....Q >40mS, V1-V2
QT	383	. ABNORMAL T, CONSIDER ISCHEMIA, LATERAL LEADS.....T <-0.20mV, I aVL V5 V6
QTcB	437	. BASELINE WANDER IN LEAD(S) I,II,aVR,aVF,V1,V3,V4,V5,V6
QTcF	418	
--AXIS--		
P	51	
QRS	-32	
T	149	

- ABNORMAL ECG -

12 Lead; Standard Placement Unconfirmed Diagnosis



Device: Speed: 25 mm/sec Limb: 10 mm/mV Chest: 10.0 mm/mV F 60~ 0.15-150 Hz 100B CL P?